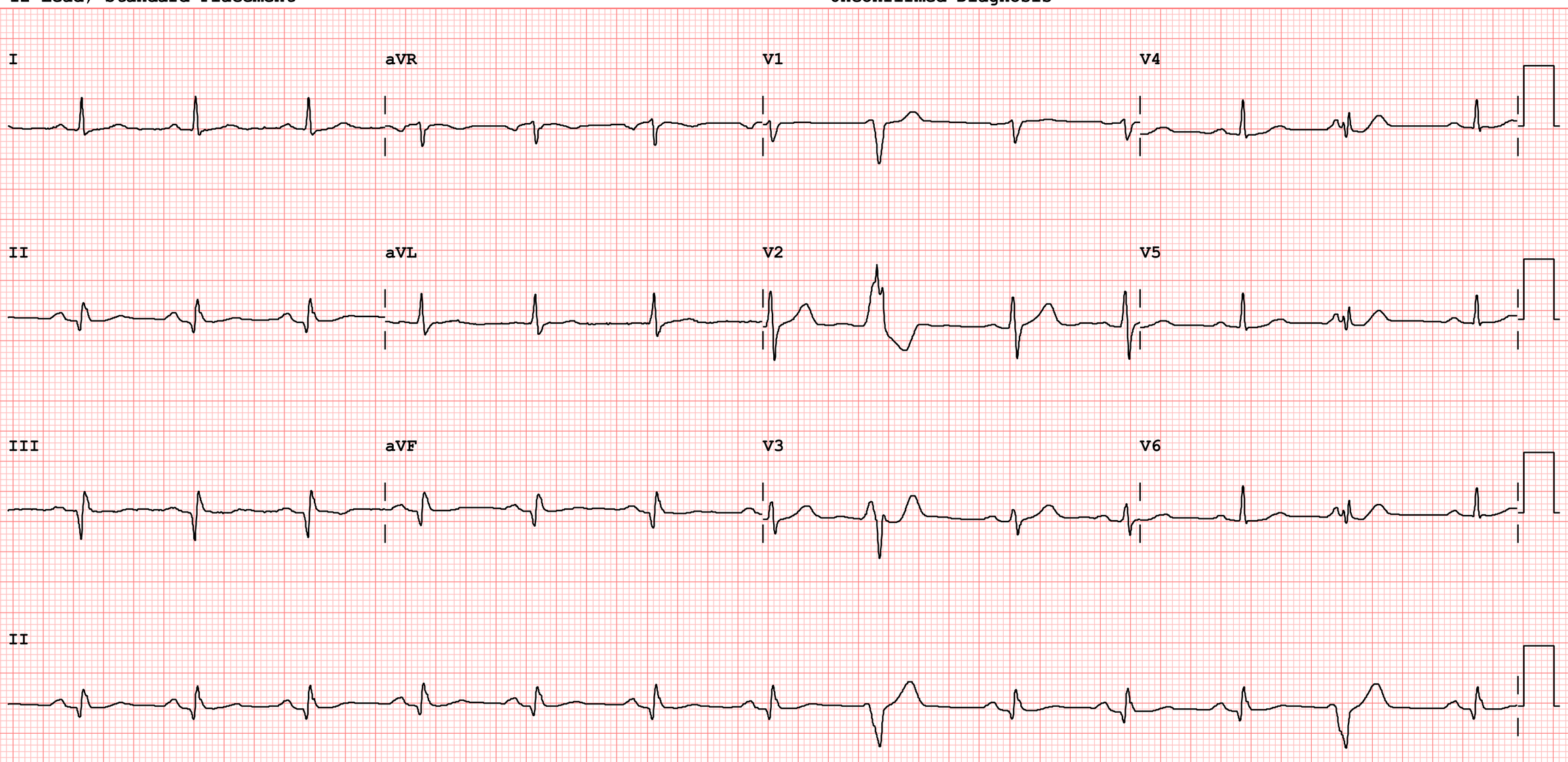
KASIDI VENKATREDDY 01/10/2021 12:07:50

64 Years Male SRINIVASA HEART CENTRE,HNK,WGL.

Rate	79	. SINUS RHYTHM.....normal P axis, V-rate 50- 99
RR	759	. MULTIPLE VENTRICULAR PREMATURE COMPLEXES.....V complexes w/ short R-R intervls
PR	174	. ABNORMAL R-WAVE PROGRESSION, EARLY TRANSITION.....QRS area>0 in V2
QRSD	98	. INFERIOR INFARCT, OLD.....Q >35mS, II III aVF
QT	362	
QTcB	416	
QTcF	397	
--AXIS--		
P	57	
QRS	25	
T	25	

- ABNORMAL ECG -

12 Lead; Standard Placement Unconfirmed Diagnosis



Device: Speed: 25 mm/sec Limb: 10 mm/mV Chest: 10.0 mm/mV F 60~ 0.15-150 Hz 100B CL P?